GANNU VENUGOPAL 11/01/2021 13:46:01

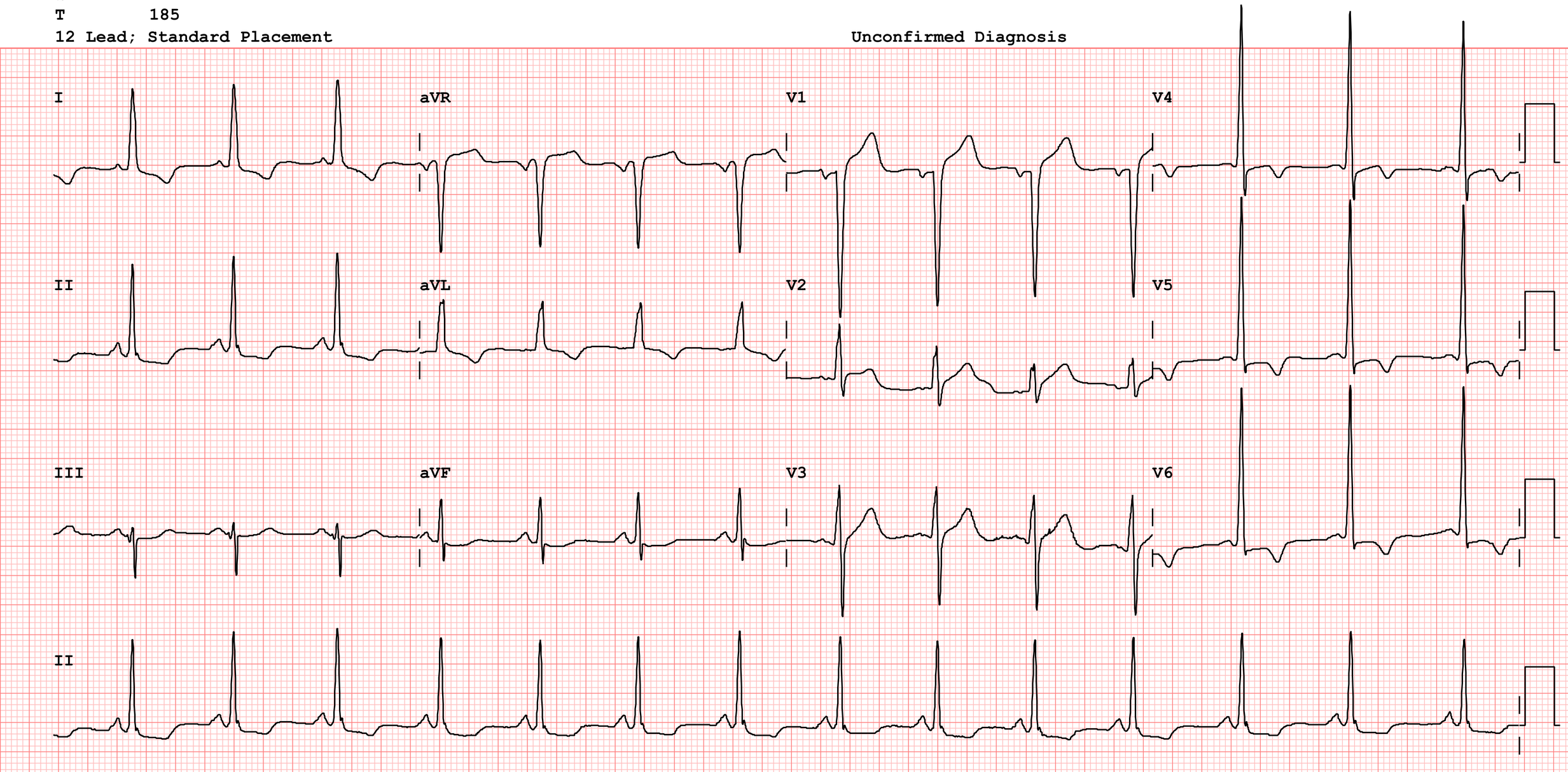
57 Years Male SRINIVASA HEART CENTRE,HNK,WGL.

Rate	86	. SINUS RHYTHM.....normal P axis, V-rate 50- 99
RR	698	. ABNORMAL R-WAVE PROGRESSION, EARLY TRANSITION.....QRS area>0 in V2
PR	124	. LVH WITH SECONDARY REPOLARIZATION ABNORMALITY.....multi-LVH criteria, abnrm ST-T
QRSD	93	. ANTERIOR ST ELEVATION, PROBABLY DUE TO LVH.....ST >0.20 mV in V1-V4 & LVH
QT	367	. BASELINE WANDER IN LEAD(S) V1,V2,V4,V5
QTcB	439	
QTcF	414	
--AXIS--		
P	68	
QRS	20	
T	185	

- ABNORMAL ECG -

12 Lead; Standard Placement

Unconfirmed Diagnosis



Device: Speed: 25 mm/sec Limb: 10 mm/mV Chest: 10.0 mm/mV F 60~ 0.15-150 Hz 100B CL P?